

roots

the international C.E. magazine of endodontics

4²⁰¹⁵



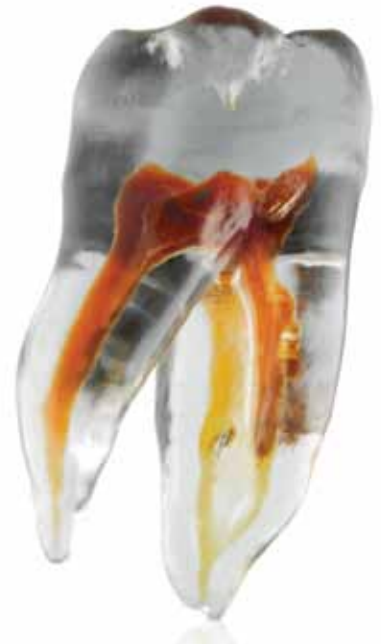

C.E. article

Endodontic diagnosis

technique

Removing separated files

events

Looking back on AAE15



TERAUCHI FILE RETRIEVAL KIT



The Terauchi File Retrieval Kit (TFRK) makes removal of separated file segments manageable and predictable for every clinician.



This micro-lasso is a technological innovation that will change the nature of file retrieval. The device is comprised of a micro-lasso at the end of a stainless steel cannula with a sliding handle that tightens the loop when pulled. File fragments can be removed with ease—making what was a frustrating process a simple and straightforward one.

Order today, call **(888) 426-7780** or visit **www.DentalCadre.com**



TERAUCHI FILE RETRIEVAL KIT: ~~\$1,395~~ **\$1,299**
International shipping available.

It's all about saving teeth



Fred Weinstein, DMD, MRCD(C),
FICD, FACD

As endodontists, we are heroes. That's because we save teeth. What we do is important. If you are like me, you not only find learning about new techniques and technology important, but you also enjoy it as well.

Perhaps you picked up this copy of *roots* at the Greater New York Dental Meeting — or maybe at one of the many other meetings — and you are reading this on the plane home. That's good, because this issue includes many helpful articles. And they are fun to read, too!

Dr. Gerald N. Glickman offers a report on endodontic diagnosis, and Dr. L. Stephen Buchanan shares his experience using the Terauchi File Retrieval Kit to remove separated files in his clinical practice. In addition, Managing Editor Fred Michmershuizen looks back on the American Association of Endodontists annual session, held earlier this year in Seattle. Were you there? It was a memorable event.

The article by Dr. Glickman, which originally appeared in AAE's *ENDODONTICS: Colleagues for Excellence* newsletter, is being made available in this issue of *roots* with the permission of the AAE. By reading this article, and then taking a short online quiz at www.DTStudyClub.com, you will gain one ADA CERP-certified C.E. credit. Keep in mind that because *roots* is a quarterly magazine, you can actually chisel four C.E. credits per year out of your already busy life without the lost revenue and time away from your practice.

To learn more about how you can take advantage of this C.E. opportunity, visit www.DTStudyClub.com. You need only register at the Dental Tribune Study Club website to access these C.E. materials free of charge. You may take the C.E. quiz after registering on the DT Study Club website.

You can also access the vast library of C.E. articles published in the AAE's clinical newsletter by visiting www.aae.org/colleagues.

I know that taking time away from your practice to pursue C.E. credits is costly in terms of lost revenue and time, and that is another reason *roots* is such a valuable publication. I hope you will enjoy this issue and that you will take advantage of the C.E. opportunity.

As always, I welcome your comments and feedback.

Sincerely,

Fred Weinstein, DMD, MRCD(C), FICD, FACD
Editor in Chief



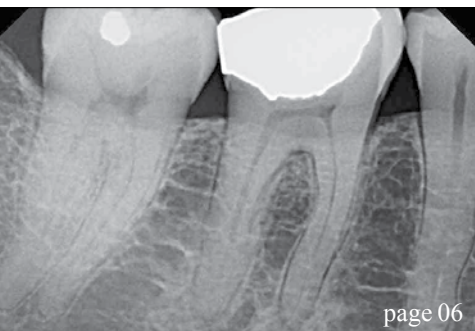

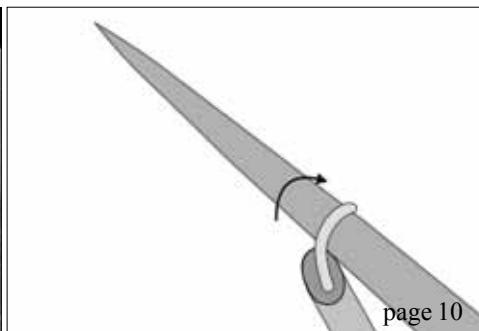

| C.E. article

- 06 Endodontic **diagnosis**
_Gerald N. Glickman, DDS, MS

| technique

- 10 Removing separated files with the
Terauchi File Retrieval Kit
_L. Stephen Buchanan, DDS, FACD, FICD

| events

- 15 Looking back on **AAE15**
_Fred Michmershuizen, Managing Editor

| industry

- 18 Wykle Research expands its
Calasept Endo line

| about the publisher

- 19 _imprint



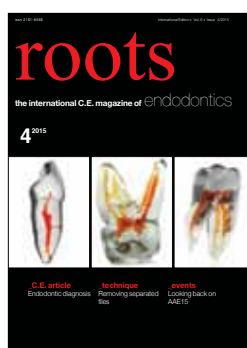

| on the cover

The images are of TrueTooth™ training replicas. Designed by Dr. L. Stephen Buchanan and re-created by a 3-D printer, these are authentic replicas of the internal and external anatomy of CT-scanned extracted teeth, with bleach-dissolvable material in the root canal passageways. TrueTooth training replicas are available exclusively from www.DEEndo.com and are patent pending. (Image/ Provided by L. Stephen Buchanan, DDS, FICD, FACD)



CALASEPT® Endo-line

CALASEPT® Irrigation needles Double side vent

NEW

CALASEPT Irrigation Needles

- * Double side vented
- * With luer lock hub
- * Bendable
- * High quality stainless steel
- * Sterile and disposable
- * Easy for cleaning out the canals
- * Container packed



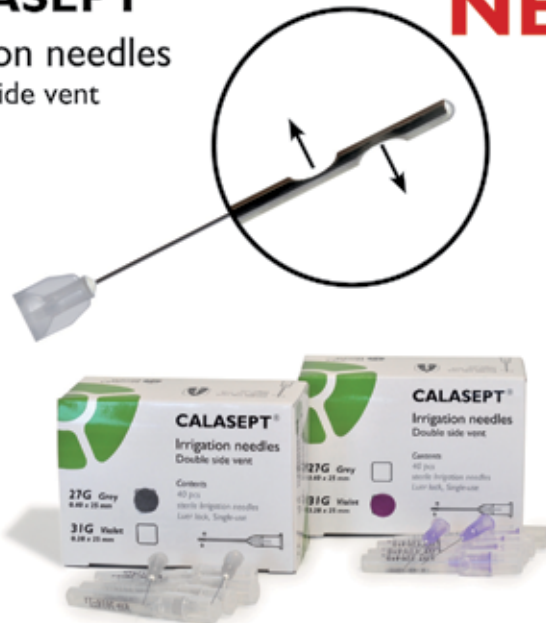

CALASEPT® Plus Calcium Hydroxide

NEW

CALASEPT PLUS

- * More than 41% calcium hydroxide
- * Optimal calcium release
- * Strong bactericidal effect pH 12.4
- * Flexi-needle for precise and deep application



**Call Wykle Research for a Free sample
of our Calasept products 800-859-6641**

Distributed by:

Made by:



**WYKLE
RESEARCH, INC.**
2222 College Parkway,
Carson City, NV 89706
Tel. 800-859-6641
Fax. 888-329-9955
www.wykleresearch.com

Endodontic diagnosis

Author_Gerald N. Glickman, DDS, MS, MBA, JD

_c.e. credit

This article qualifies for C.E. credit. To take the C.E. quiz, log on to www.dtstudyclub.com. Click on 'C.E. articles' and search for this edition (Roots C.E. Magazine — 4/2015). If you are not registered with the site, you will be asked to do so before taking the quiz. You may also access the quiz by using the QR code below.



Historically, there have been a variety of diagnostic classification systems advocated for determining endodontic disease.¹ Unfortunately, the majority of them have been based upon histopathological findings rather than clinical findings, often leading to confusion, misleading terminology, and incorrect diagnoses.² A key purpose of establishing a proper pulpal and periapical diagnosis is to determine what clinical treatment is needed.^{3,4} For example, if an incorrect assessment is made, then improper management may result. This could include performing endodontic treatment when it is not needed or providing no treatment or some other therapy when root canal treatment is truly indicated. Another important purpose of establishing a universal classification system is to allow for communication between educators, clinicians, students and researchers. A simple and practical system that uses terms related to clinical findings is essential and will help clinicians understand the progressive nature of pulpal and periapical disease, directing them to the most appropriate treatment approach for each condition.

In 2008, the American Association of Endodontists held a consensus conference to standardize diagnostic terms used in endodontics.¹ The goals were to propose universal recommendations regarding endodontic diagnoses; develop a standardized definition of key diagnostic terms that will be generally accepted by endodontists, educators, test construction experts, third parties, generalists and other specialists, and students; resolve concerns about testing and interpretation of results; and determine the radiographic criteria, objective test results, and clinical criteria

needed to validate the diagnostic terms established at the conference. Both the AAE and the American Board of Endodontics have accepted these terms and recommend their usage across all dental disciplines and health care professions.⁵⁻⁷ Each of the following diagnostic terms will be defined with typical respective clinical and radiographic characteristics along with representative case examples when appropriate. However, clinicians must recognize that diseases of the pulp and periapical tissues are dynamic and progressive and, as such, signs and symptoms will vary depending on the stage of the disease and the patient status. Coupled with this are the limitations associated with current pulp testing modalities as well as clinical and radiographic examination techniques. In order to render proper treatment, a complete endodontic diagnosis must include both a pulpal and a periapical diagnosis for each tooth evaluated.

_Examination and diagnostic procedures

Endodontic diagnosis is similar to a jigsaw puzzle — diagnosis cannot be made from a single isolated piece of information.⁴ The clinician must systematically gather all of the necessary information to make a "probable" diagnosis. When taking the medical and dental history, the clinician should already be formulating in his or her mind a preliminary but logical diagnosis, especially if there is a chief complaint. The clinical and radiographic examinations in combination with a thorough periodontal evaluation and clinical testing (pulp and periapical tests) are then used to confirm

Examination procedures required to make an endodontic diagnosis (8)

Medical/dental history	Past/recent treatment, drugs
Chief complaint (if any)	How long, symptoms, duration of pain, location, onset, stimuli, relief, referred, medications
Clinical exam	Facial symmetry, sinus tract, soft tissue, periodontal status (probing, mobility), caries, restorations (defective, newly placed?)
Clinical testing: pulp tests	Cold, electric pulp test, heat
periapical tests	Percussion, palpation, Tooth Slooth (biting)
Radiographic analysis	New periapicals (at least 2), bitewing, cone beam-computed tomography
Additional tests	Transillumination, selective anesthesia, test cavity

(Table/Provided by American Association of Endodontists)



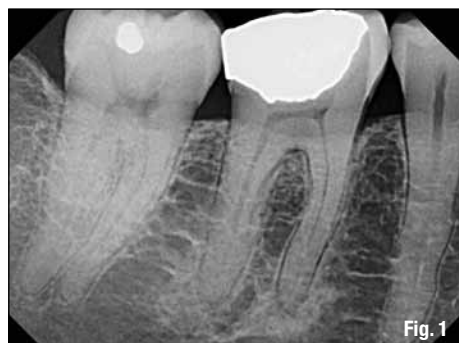

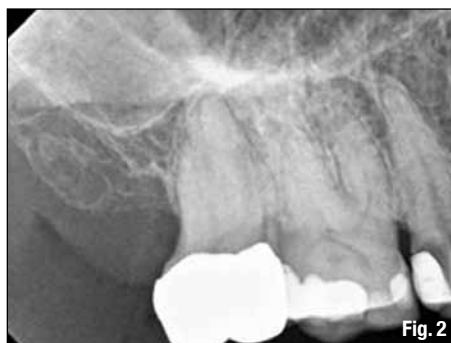

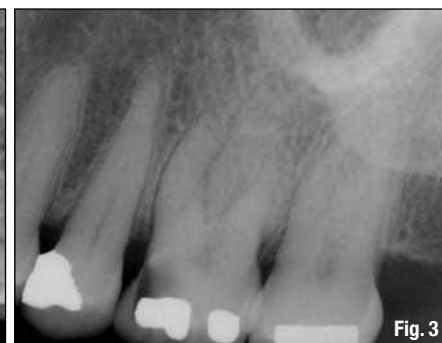

the preliminary diagnosis.⁴ In some cases, the clinical and radiographic examinations are inconclusive or give conflicting results, and as a result, definitive pulp and periapical diagnoses cannot be made. It is also important to recognize that treatment should not be rendered without a diagnosis, and in these situations, the patient may have to wait and be reassessed at a later date or be referred to an endodontist.

Diagnostic terminology approved by the American Association of Endodontists and the American Board of Endodontics⁵⁻⁷

Pulpal diagnoses⁹⁻¹⁴

Normal pulp is a clinical diagnostic category in which the pulp is symptom-free and normally responsive to pulp testing. Although the pulp may not be histologically normal, a "clinically" normal pulp results in a mild or transient response to thermal cold testing, lasting no more than one to two seconds after the stimulus is removed. One cannot arrive at a probable diagnosis without comparing the tooth in question with adjacent and contralateral teeth. It is best to test the adjacent teeth and contralateral teeth first so that the patient is familiar with the experience of a normal response to cold.

Reversible pulpitis is based upon subjective and objective findings indicating that the inflammation should resolve and the pulp return to normal following appropriate management of the etiology. Discomfort is experienced when a stimulus such as cold or sweet is applied and goes away within a couple of seconds following the removal of the stimulus. Typical etiologies may include exposed dentin (dental sensitivity), caries or deep restorations. There are no significant radiographic changes in the periapical region of the suspect tooth and the pain experienced is not spontaneous. Following the management of the etiology (e.g. caries removal plus restoration; covering the exposed dentin), the tooth requires further evaluation to determine whether the "reversible pulpitis" has returned to a normal status. Although dental sensitivity per se is not an inflammatory process, all of the symptoms of this entity mimic those of a reversible pulpitis.

Symptomatic irreversible pulpitis is based on subjective and objective findings that the vital inflamed pulp is incapable of healing and that root canal treatment is indicated. Characteristics may include sharp pain upon thermal stimulus, lingering pain (often 30 seconds or longer after stimulus removal), spontaneity (unprovoked pain) and referred pain. Sometimes the pain may be accentuated by postural changes such as lying down or bending over and over-the-counter analgesics are typically ineffective. Common etiologies may include deep caries, extensive restorations, or fractures exposing the pulpal tissues. Teeth with symptomatic irreversible pulpitis may be difficult to diagnose because the inflammation has not yet reached the periapical tissues, thus resulting in no pain or discomfort to percussion. In such cases, dental history and thermal testing are the primary tools for assessing pulpal status.

Asymptomatic irreversible pulpitis is a clinical diagnosis based on subjective and objective findings indicating that the vital inflamed pulp is incapable of healing and that root canal treatment is indicated. These cases have no clinical symptoms and usually respond normally to thermal testing but may have had trauma or deep caries that would likely result in exposure following removal.

Pulp necrosis is a clinical diagnostic category indicating death of the dental pulp, necessitating root canal treatment. The pulp is non-responsive to pulp testing and is asymptomatic. Pulp necrosis by itself does not cause apical periodontitis (pain to percussion or radiographic evidence of osseous breakdown) unless the canal is infected. Some teeth may be non-responsive to pulp testing because of calcification, recent history of trauma, or simply the tooth is just not responding. As stated previously, this is why all testing must be of a comparative nature (e.g. patient may not respond to thermal testing on any teeth).

Previously treated is a clinical diagnostic category indicating that the tooth has been endodontically treated and the canals are obturated with various filling materials other than intracanal medicaments. The tooth typically does not respond to thermal or electric pulp testing.

Previously initiated therapy is a clinical diagnostic category indicating that the tooth has been previ-

(Photos/Provided by American Association of Endodontists)



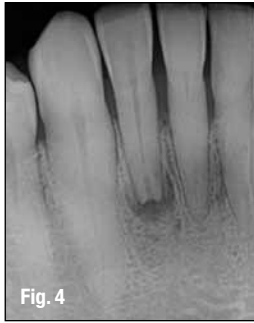

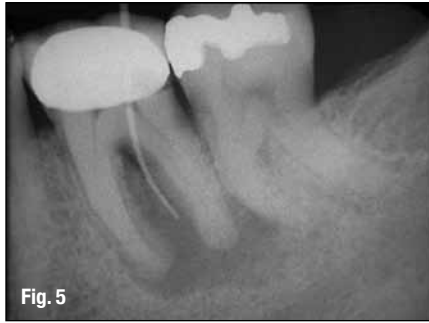

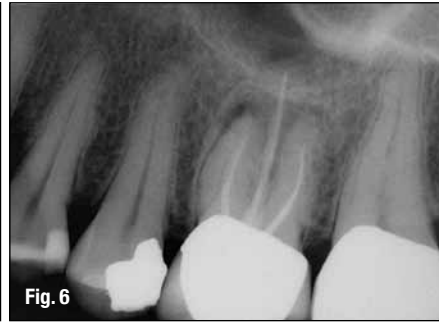

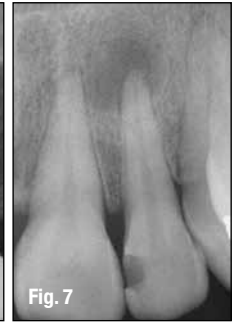

ously treated by partial endodontic therapy such as pulpotomy or pulpectomy. Depending on the level of therapy, the tooth may or may not respond to pulp testing modalities.

Apical diagnoses⁹⁻¹⁴

Normal apical tissues are not sensitive to percussion or palpation testing, and radiographically, the lamina dura surrounding the root is intact and the periodontal ligament space is uniform. As with pulp testing, comparative testing for percussion and palpation should always begin with normal teeth as a baseline for the patient.

Symptomatic apical periodontitis represents inflammation, usually of the apical periodontium, producing clinical symptoms involving a painful response to biting and/or percussion or palpation. This may or may not be accompanied by radiographic changes (i.e. depending upon the stage of the disease, there may be normal width of the periodontal ligament or there may be a periapical radiolucency). Severe pain to percussion and/or palpation is highly indicative of a degenerating pulp and root canal treatment is needed.

Asymptomatic apical periodontitis is inflammation and destruction of the apical periodontium that is of pulpal origin. It appears as an apical radiolucency and does not present clinical symptoms (no pain on percussion or palpation).

Chronic apical abscess is an inflammatory reaction to pulpal infection and necrosis characterized by gradual onset, little or no discomfort and an intermittent discharge of pus through an associated sinus tract. Radiographically, there are typically signs of osseous destruction such as a radiolucency. To identify the source of a draining sinus tract when present, a gutta-percha cone is carefully placed through the stoma or opening until it stops and a radiograph is taken.

Acute apical abscess is an inflammatory reaction to pulpal infection and necrosis characterized by rapid onset, spontaneous pain, extreme tenderness of the tooth to pressure, pus formation and swelling of associated tissues. There may be no radiographic signs of destruction and the patient often experiences malaise, fever and lymphadenopathy.

Condensing osteitis is a diffuse radiopaque

lesion representing a localized bony reaction to a low-grade inflammatory stimulus usually seen at the apex of the tooth.

_Diagnostic case examples

A mandibular right first molar had been hypersensitive to cold and sweets over the past few months but the symptoms have subsided (Fig. 1). Now there is no response to thermal testing and there is tenderness to biting and pain to percussion. Radiographically, there are diffuse radiopacities around the root apices. Diagnosis: Pulp necrosis; symptomatic apical periodontitis with condensing osteitis. Non-surgical endodontic treatment is indicated followed by a build-up and crown. Over time the condensing osteitis should regress partially or totally.¹⁵

Following the placement of a full gold crown on the maxillary right second molar, a patient complained of sensitivity to both hot and cold liquids; now the discomfort is spontaneous (Fig. 2). Upon application of Endo-Ice® on this tooth, the patient experienced pain and upon removal of the stimulus, the discomfort lingered for 12 seconds. Responses to both percussion and palpation were normal; radiographically, there was no evidence of osseous changes. Diagnosis: Symptomatic irreversible pulpitis; normal apical tissues. Non-surgical endodontic treatment is indicated; access is to be repaired with a permanent restoration. Note that the maxillary second premolar has severe distal caries; following evaluation, the tooth was diagnosed with symptomatic irreversible pulpitis (hypersensitive to cold, lingering eight seconds); symptomatic apical periodontitis (pain to percussion).

A maxillary left first molar has occlusal-mesial caries and the patient has been complaining of sensitivity to sweets and to cold liquids (Fig. 3). There is no discomfort to biting or percussion. The tooth is hyper-responsive to Endo-Ice with no lingering pain. Diagnosis: reversible pulpitis; normal apical tissues. Treatment would be excavation of the caries followed by placement of a permanent restoration. If the pulp is exposed, treatment would be non-surgical endodontic treatment followed by a permanent restoration such as a crown.

A mandibular right lateral incisor has an apical

radiolucency that was discovered during a routine examination (Fig. 4). There was a history of trauma more than 10 years ago and the tooth was slightly discolored. The tooth did not respond to Endo-Ice or to the EPT; the adjacent teeth responded normally to pulp testing. There was no tenderness to percussion or palpation in the region. Diagnosis: pulp necrosis; asymptomatic apical periodontitis. Treatment is non-surgical endodontic treatment followed by bleaching and permanent restoration.

A mandibular left first molar demonstrates a relatively large apical radiolucency encompassing both the mesial and distal roots along with furcation involvement (Fig. 5). Periodontal probing depths were all within normal limits. The tooth did not respond to thermal (cold) testing and both percussion and palpation elicited normal responses. There was a draining sinus tract on the mid-facial of the attached gingiva that was traced with a gutta-percha cone. There was recurrent caries around the distal margin of the crown. Diagnosis: pulp necrosis; chronic apical abscess. Treatment is crown removal, non-surgical endodontic treatment and placement of a new crown.

A maxillary left first molar was endodontically treated more than 10 years ago (Fig. 6). The patient is complaining of pain when biting over the past three months. There appear to be apical radiolucencies around all three roots. The tooth was tender to both percussion and to the Tooth Slooth®. Diagnosis: previously treated; symptomatic apical periodontitis. Treatment is nonsurgical endodontic retreatment followed by permanent restoration of the access cavity.

A maxillary left lateral incisor exhibits an apical radiolucency (Fig. 7). There is no history of pain and the tooth is asymptomatic. There is no response to Endo-Ice or to the EPT, whereas the adjacent teeth respond normally to both tests. There is no tenderness to percussion or palpation. Diagnosis: pulp necrosis; asymptomatic apical periodontitis. Treatment is nonsurgical endodontic treatment and placement of a permanent restoration.

References

- Glickman GN. AAE consensus conference on diagnostic terminology: background and perspectives. J Endod 2009;35:1619.
- Seltzer S, Bender IB, Ziontz M. The dynamics of pulp inflammation: correlations between diagnostic data and actual histologic findings in the pulp. Oral Surg Oral Med Oral Pathol 1963;16:846-71;969-977.
- Berman LH, Hartwell GR. Diagnosis. In: Cohen S, Hargreaves KM, eds. Pathways of the Pulp, 11th ed. St. Louis, Mo.: Mosby/Elsevier; 2011:2-39.
- Schweitzer JL. The endodontic diagnostic puzzle. Gen Dent 2009; Nov/Dec. 560-567.
- AAE Consensus Conference Recommended Diagnostic Terminology. J Endod 2009;35:1634.
- American Association of Endodontists. Glossary of Endodontic Terms. 8th ed. 2012.
- Glickman GN, Bakland LK, Fouad AF, Hargreaves KM, Schwartz SA. Diagnostic terminology: report of an online survey. J Endod 2009;35:1625.
- Abbott PV, Yu C. A clinical classification of the status of the pulp and the root canal system. Aust Dent J 2007;52 (Endod Suppl):S17-31.
- Jafarzadeh H, Abbott PV. Review of pulp sensibility tests. Part 1: general information and thermal tests. Int Endod J 2010;43:738-762.
- Jafarzadeh H, Abbott PV. Review of pulp sensibility tests. Part II: electric pulp tests and test cavities. Int Endod J 2010;43:945-958.
- Newton CW, Hoen MM, Goodis HE, Johnson BR, McClanahan SB. Identify and determine the metrics, hierarchy, and predictive value of all the parameters and/or methods used during endodontic diagnosis. J Endod 2009;35:1635.
- Levin LG, Law AS, Holland GR, Abbot PV, Roda RS. Identify and define all diagnostic terms for pulpal health and disease states. J Endod 2009;35:1645.
- Gutmann JL, Baumgartner JC, Gluskin AH, Hartwell GR, Walton RE. Identify and define all diagnostic terms for periapical/periradicular health and disease states. J Endod 2009;35:1658.
- Rosenberg PA, Schindler WG, Krell KV, Hicks ML, Davis SB. Identify the endodontic treatment modalities. J Endod 2009;35:1675.
- Green TL, Walton RE, Clark JM, Maixner D. Histologic examination of condensing osteitis in cadaver specimens. J Endod 2013; 39:977-979.

This article originally appeared in ENDODONTICS: Colleagues for Excellence, Fall 2013. Reprinted with permission from the American Association of Endodontists, ©2013. The AAE clinical newsletter is available at www.aae.org/colleagues.

_about the author

roots

Gerald N. Glickman is professor and chair of the Department of Endodontics and director of graduate endodontics at Texas A&M University Baylor College of Dentistry in Dallas. He received an MS degree in microbiology from the University of Kentucky, a DDS from the Ohio State University, a GPR certificate from the University of Florida, a certificate and MS in endodontics from Northwestern University, an MBA from Southern Methodist University and a JD from Texas A&M University. He is past president of the American Board of Endodontics, the American Association of Endodontists and the American Dental Education Association. He is a fellow of both the American College of Dentists and the International College of Dentists. He is also a founding member of the Commission for Change and Innovation in Dental Education (CCI). He maintains a part-time practice limited to endodontics in Dallas.

