

laser

the international C.E. magazine of laser dentistry

1 2012



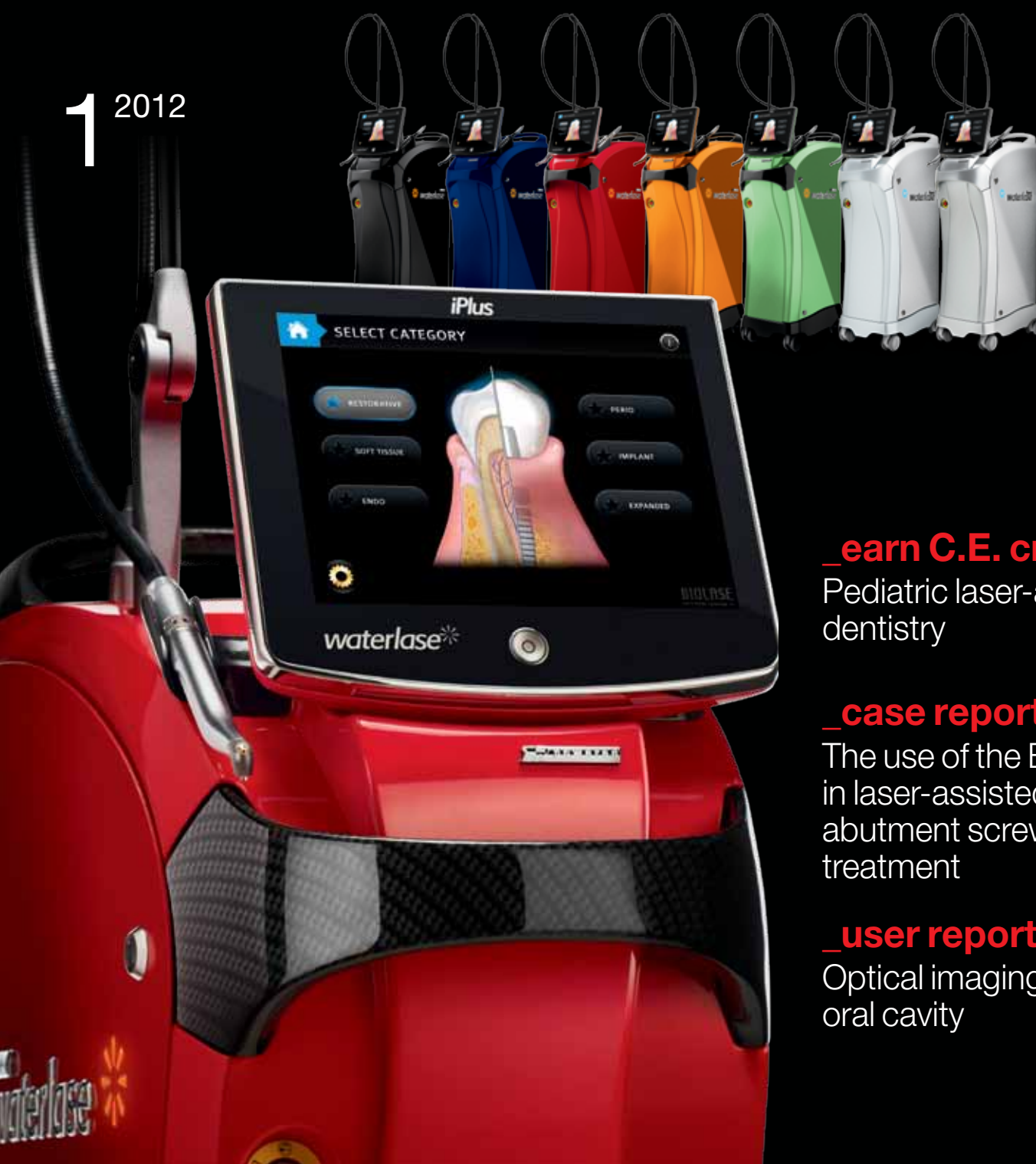

_earn C.E. credit
Pediatric laser-assisted
dentistry

_case report
The use of the Er:YAG
in laser-assisted broken
abutment screw
treatment

_user report
Optical imaging in the
oral cavity

THEIR CHOICE. THEIR LASER.

FROM DAY ONE, OUR MISSION IS A PICASSO IN EVERY OFFICE AND EVERY OPERATORY AROUND THE WORLD. PROVIDING EDUCATION ON HOW TO INTEGRATE LASERS IS THE REASON THAT MORE DENTISTS AROUND THE WORLD CHOOSE AMD LASERS FOR THEIR LASER NEEDS.



"You could pay more, but you won't get more. This should be your new laser."

David Hornbrook, D.D.S., F.A.A.C.D.



"...recognized laser leader, superior products."

Larry Rosenthal, D.D.S.



"...visionary company... superior laser!"

Howard Glazer D.D.S., F.A.G.D.



"...impressive; every dentist should own one."

Ross Nash, D.D.S.



"User-friendly, priced perfectly."

Louis Malcmacher, D.D.S.



"...cost-effective, clinically efficient..."

Glenn van As, D.D.S.

#1 Lasers in the World

You



townie
choice
awards 2010



townie
choice
awards 2011



AMD LASERS®
A DENTSPLY International Company



YOUR CHOICE. YOUR LASER.

FOR A LIMITED TIME, YOU CHOOSE HOW YOU SAVE WHEN ORDERING PICASSO LASER TECHNOLOGY.



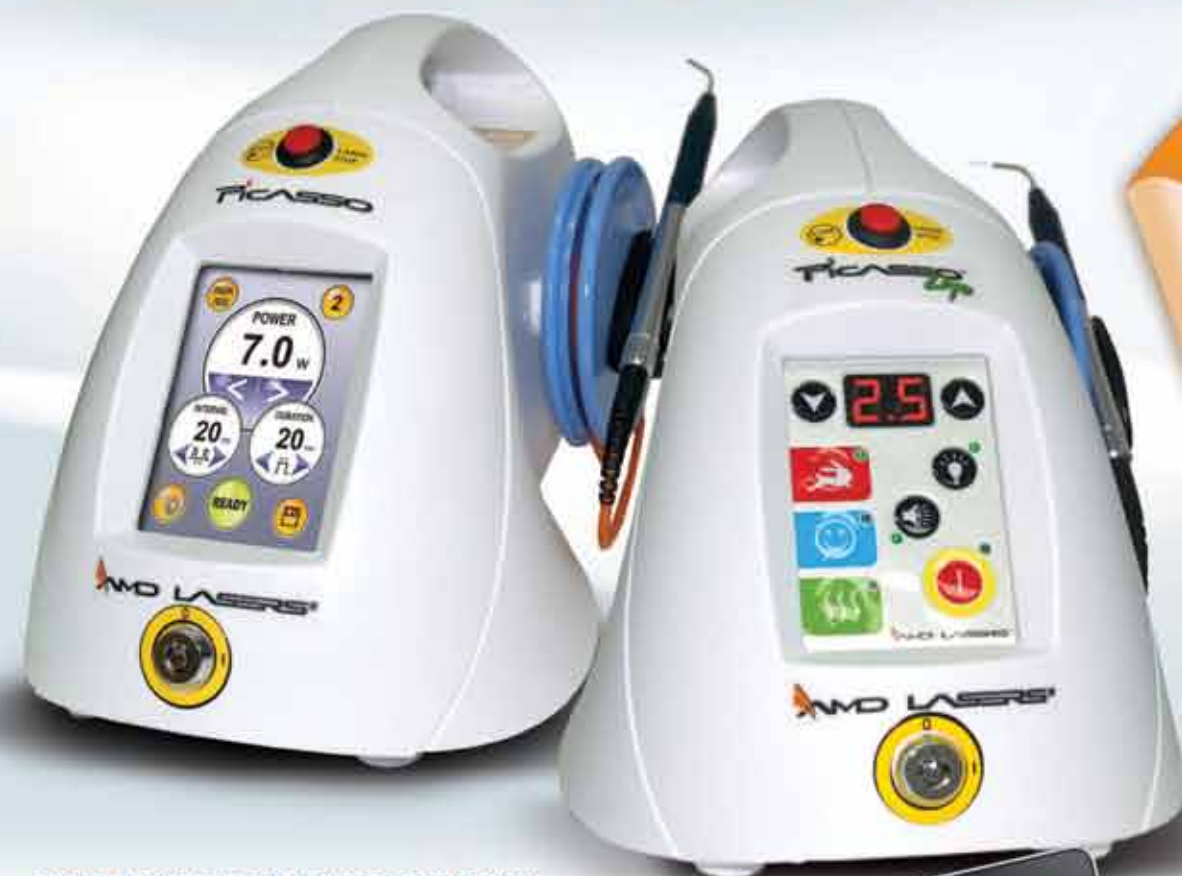

SEE US
AT THE
HINMAN
DENTAL
MEETING
IN BOOTH
#1231

ORDER PICASSO LASER TECHNOLOGY TODAY
AND CHOOSE TWO FROM THE FOLLOWING:



▶ Diode Laser: Soft-Tissue
Surgical Manuals (digital version)
by Dr. Phil Hudson

▶ Masters of Laser Dentistry
7 CE Live Training Course

▶ iPad App
with Diode Laser
Certification Course

▶ Free
Shipping

SCAN.
EXPLORE.



MULTI-COLORED
BENDABLE
DISPOSABLE TIPS
NOW AVAILABLE!



Offer may not be combined with any other offer or discount.
Offer ends March 31, 2012.

A new year means setting new goals



Torsten Oemus, Publisher
Dental Tribune International

All of us at Dental Tribune International hope that 2012 has gotten off to an excellent start for you and your staff. If you made any New Year's resolutions concerning your dental practice, we believe that **laser** can be an integral part of helping you meet your goals.

As the "Dentist CEO," you wear many hats, none of which allow for time away to pursue continuing education credits. This edition's C.E. articles include two that you can really sink your teeth into, so to speak: pediatric laser-assisted dentistry and the Er:YAG laser in periodontal surgery.

After you read the articles, visit www.DTStudyClub.com to take the short quiz and earn one unit of ADA CERP-certified C.E. credit. Because this is a quarterly magazine, you'll have the opportunity to earn at least three more C.E. credits this year. Annual subscribers to the magazine (\$50) need only register at the Dental Tribune Study Club website to access these C.E. materials free of charge. Non-subscribers may take the C.E. quiz after registering on the Dental Tribune Study Club website and paying a nominal fee.

In order to round out your learning experience in this edition, the non-C.E. articles include: meeting patient expectations with lasers; Er:YAG lasers in broken abutment screw treatment; optical imaging; Er,Cr:YSGG lasers in endodontic therapy; and photosensitizers.

It's also quite easy to extend your learning experience beyond the pages of laser with the other C.E. magazines we offer on **implants, cosmetic, CAD/CAM**, as well as three new editions launching this year titled **roots, cone beam, ortho** and **hygiene**. You will be able to find copies of every magazine upon publication on our www.dental-tribune.com website as ePaper or a PDF.

Dental Tribune America is part of the largest dental publishing network in the world, Dental Tribune International (DTI), which consists of 23 DTI license partners around the globe. The DTI network publishes a variety of dental publications that are distributed in more than 90 countries. Please visit us online at www.dental-tribune.com to see the complete list of publications we offer, and at www.DTStudyClub.com to see the complete list of online and offline C.E. opportunities available.

We wish you a successful 2012 and look forward to being with you every step of the way as you pursue your goals. If you have comments, concerns, suggestions or even a gripe or two you'd like to share with us, please do not hesitate to let us know at feedback@dental-tribune.com.

Sincerely,

A handwritten signature in black ink, appearing to read "Torsten Oemus".

Torsten Oemus
Publisher

Technology **4** Medicine™

LIGHTWALKER®

Dual Wavelength, Er:YAG & Nd:YAG

The 2 leading **LASERS**,
1 superior package.
Invest less, **Do More**.

**“BEST OF
CLASS”**

PRIDE INSTITUTE

Technology Award

#1 as recognized by
the Pride Institute
at the ADA.

Visit us @

CMW
Midwinter
#445
#446

Feb. 23-25

Hinman
Dental Meeting
#819Ζ

March 22-24

ALD
Scottsdale
Arizona
#109o

March 29-31

to receive your Bright White
LED Flashlight & enter to win
a pair of Expose Loupes!





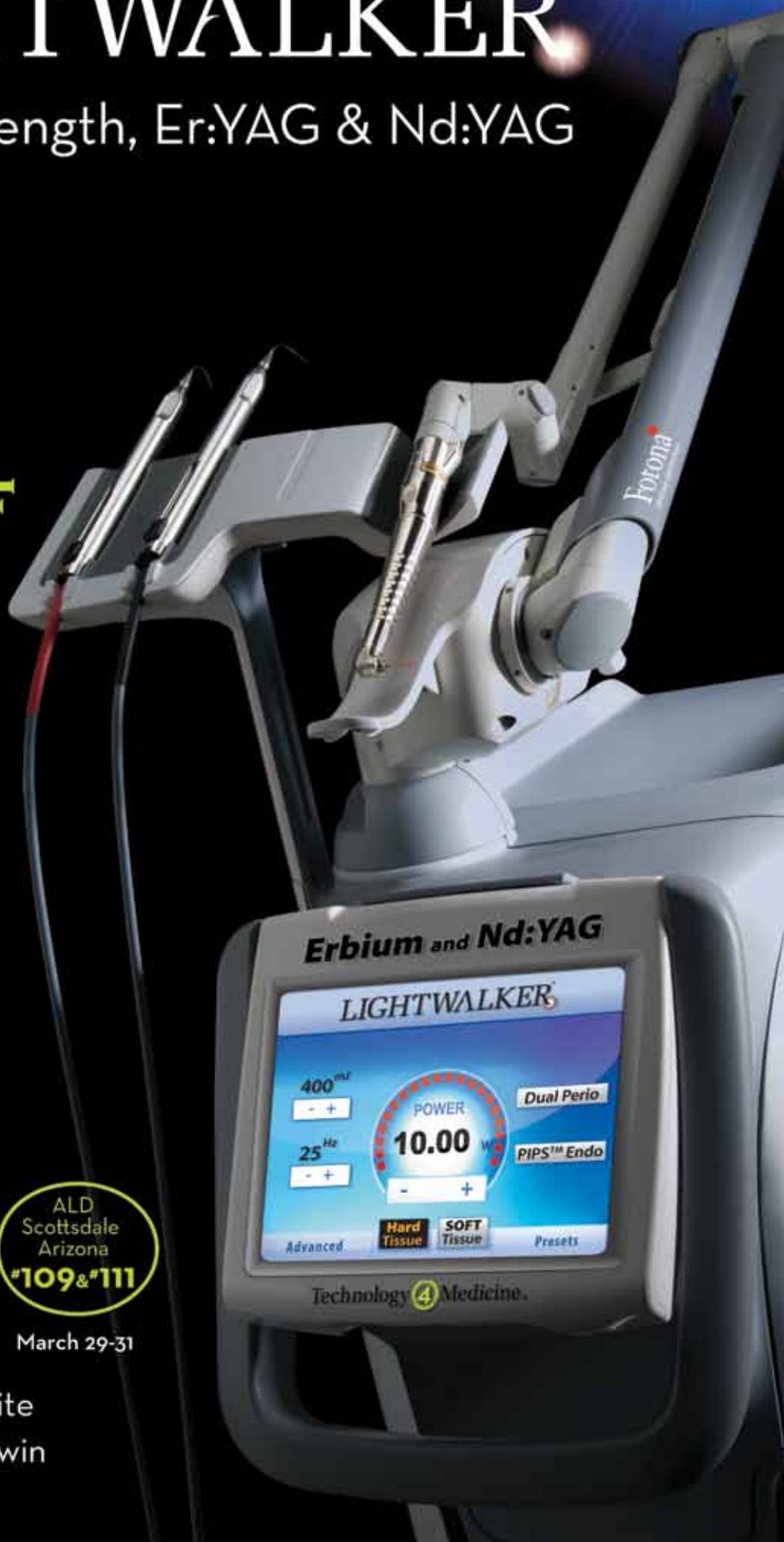

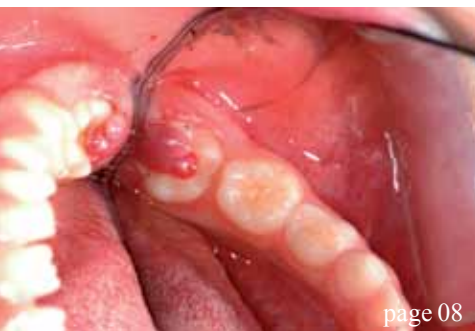

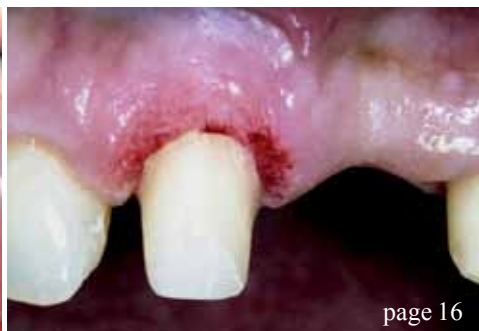

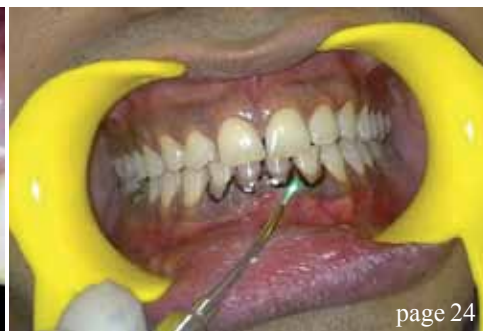

c.e. articles

- 08 **Pediatric laser-assisted dentistry: A clinical approach**
_Claudia Caprioglio, DDS, MS, Giovanni Olivi, MD, DDS, and Maria Daniela Genovese, MD, DDS
- 16 **The use of an Er:YAG laser in periodontal surgery: Clinical cases with long-term follow-up**
_Frank Y.W. Yung, DDS

case report

- 24 **Lase to amaze**
_Kirpa Johar, BDS, MSc
- 26 **The use of the Er:YAG in laser-assisted broken abutment screw treatment**
_Avi Reyhanian, DDS, Steven Parker, BDS, LDS, RCS, MFGDP, Joshua Moshonov, DMD, and Natan Fuhrman, DDS

user report

- 32 **Optical imaging in the oral cavity**
_Danielle Le, Anh Le, Jennifer Holtzman, Joel Epstein and Petra Wilder-Smith, DDS, PhD
- 40 **The clinical use of the Er,Cr:YSGG laser in endodontic therapy**
_Justin Kolnick, DDS
- 45 **Photosensitizers in dentistry**
_D. Koteeswaran, MDS, FICD, C. Pravda, DMD, and Ekta Ingle, DMD

about the publisher

- 48 _submissions
50 _imprint



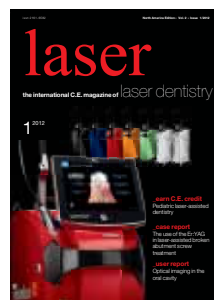

on the cover

Cover images provided by Biolase





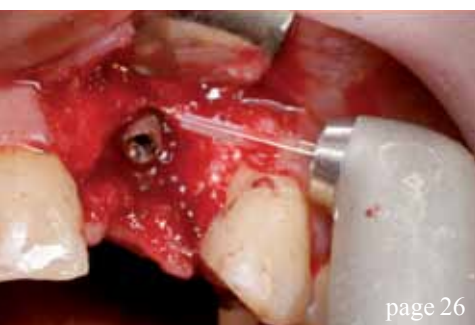

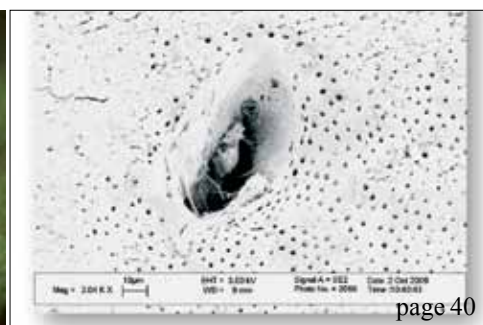

LATEST ADVANCES IN LASER DENTISTRY 2012 WCLI SUPER SYMPOSIUM

SAN DIEGO MARRIOTT MARQUIS AND MARINA
JUNE 7-10, 2012 • SAN DIEGO, CA



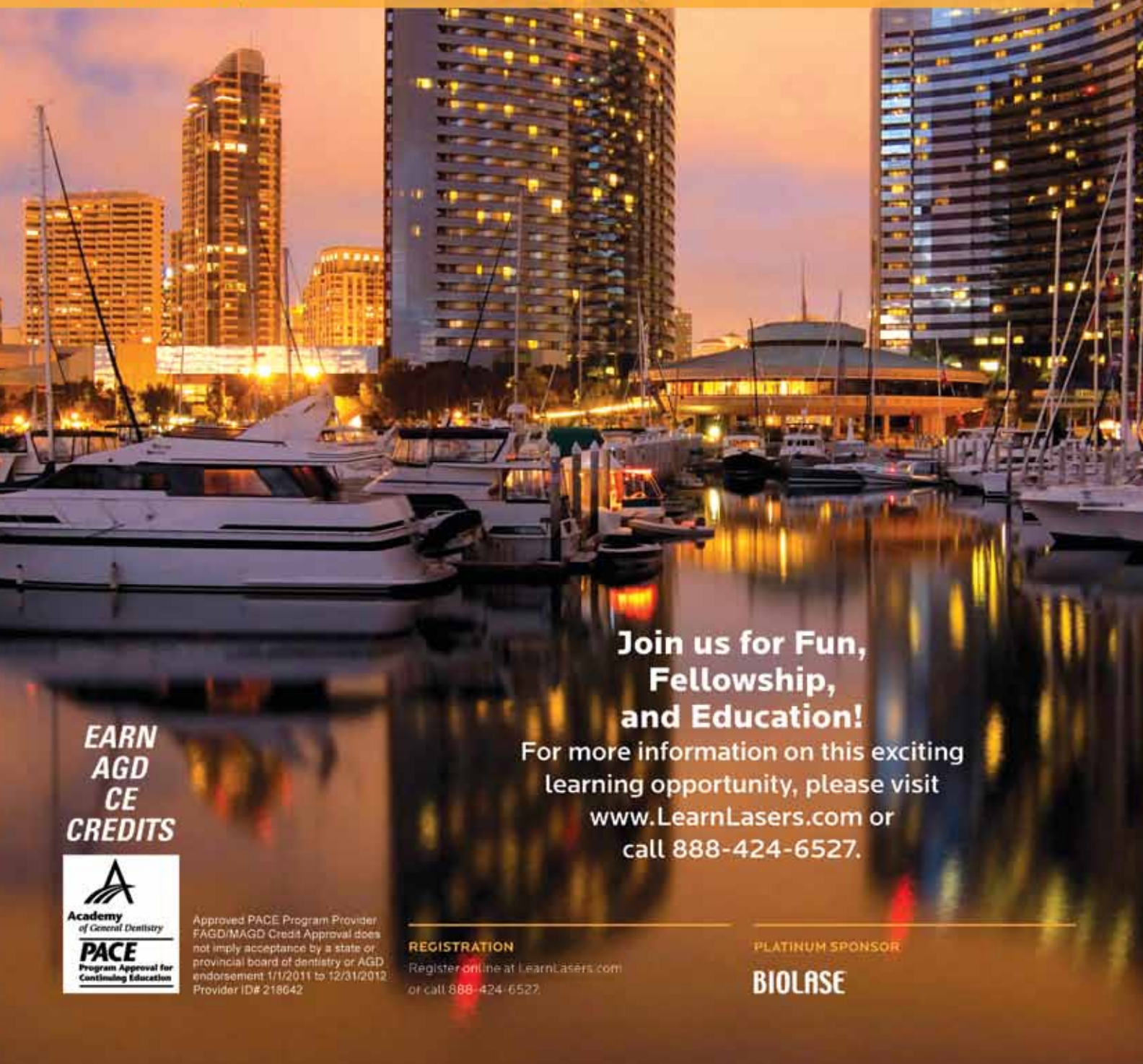

**Join us for Fun,
Fellowship,
and Education!**

For more information on this exciting
learning opportunity, please visit
www.LearnLasers.com or
call 888-424-6527.

**EARN
AGD
CE
CREDITS**



Approved PACE Program Provider
FAGD/MAGD Credit Approval does
not imply acceptance by a state or
provincial board of dentistry or AGD
endorsement 1/1/2011 to 12/31/2012
Provider ID# 218642

REGISTRATION

Register online at LearnLasers.com
or call 888-424-6527.

PLATINUM SPONSOR

BIOLASE

Pediatric laser-assisted dentistry: A clinical approach

Authors _Claudia Caprioglio, DDS, MS, Giovanni Olivi, MD, DDS, and Maria Daniela Genovese, MD, DDS

_c.e. credit part 1

This article qualifies for C.E. credit. To take the C.E. quiz, log on to www.dtstudyclub.com. The quiz will be available on Feb. 16.

_Abstract

The approach to pediatric dental patients demands close cooperation between dentists, parents and the children. Laser-assisted therapy is a modern and effective strategy. Laser technology has a wide application in dental care and treatment, oral traumatology and minor surgical procedures, and is suitable for the treatment both of primary and permanent teeth. The authors' aim is to stimulate more extensive scientific research in this area and to offer a clinical overview, showing also some clinical procedures.

_Introduction

One of the main roles of the pediatric dentist is to provide effective education on prevention in order to reduce the incidence of dental and oral disease throughout childhood and adolescence and into adulthood.

In this context, it is essential never to lose sight of a key aim: tissue preservation. Preferably, this is achieved by preventing disease from occurring in the first place, and by arresting its progress when it does

occur. But tissue preservation also means removing diseased tissue and restoring defects with as little tissue loss as possible.

Today, we are assisted in this endeavour by techniques allowing early diagnosis (digital radiology with low radiation emission, diagnostic lasers and the dental operative microscope) and minimally invasive therapy (ozone therapy, air abrasion, rotary instruments for micropreparation and lasers). Laser-supported dental diagnosis and treatment, which allows us to meet the important aim of "filling without drilling," is an excellent approach from the tissue preservation point of view and, as reported by Martens¹ and reiterated by Gutknecht², "children are the first in line to receive dental laser treatment."

In this paper we will look at the use of the Erbium family of lasers in soft- and hard-tissue ablation, and also at how other lasers (diode, Nd:YAG, CO₂) can help to make a trip to the dentist a minimally invasive and stress-free experience,^{3,4} which for children is particularly important.

The laser is a new instrument in pediatric dentistry that sometimes complements and sometimes replaces traditional techniques. Lasers, which are available in a variety of types with different wavelengths

Fig. 1 _Female patient, 6.2 years old. Due to 3.6 eruption, hyperplastic tissue has formed.

Figs. 2 a, b _Immediately after erbium excision: laser-assisted gingivoplasty procedure (a) and clinical outcome (b).





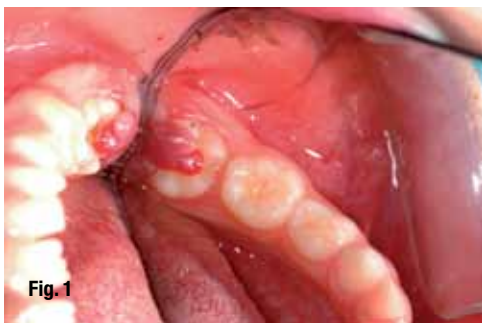

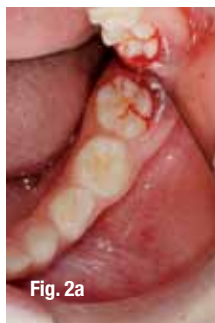

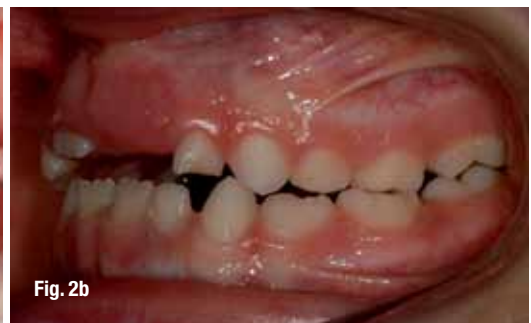

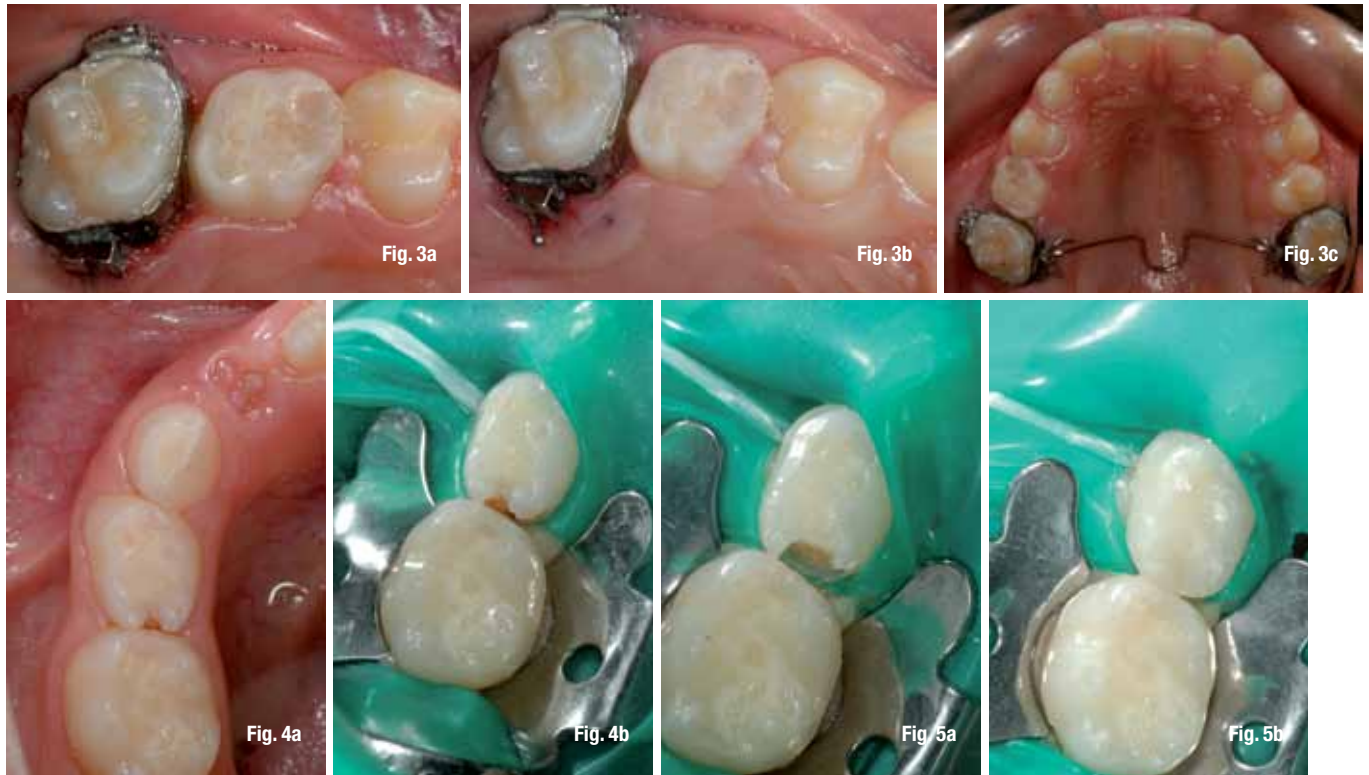

(see Table I, page 15), have a number of possible applications and can be used to treat both soft and hard oral tissue (see Table II, page 15).

Without going into the physics of laser therapy in detail, it is necessary to appreciate that different wavelengths interact differently with different chromophores (hemoglobin, water, hydroxyapatite) contained in the target tissue (mucous membranes, gingiva, dental tissue) and therefore that the therapeutic effect is determined by the optical affinity and coefficient of absorption of the target tissue for the given wavelength.

Soft-tissue applications of lasers in pediatric dentistry

Oral surgery

Lasers offer a series of important advantages in the treatment of oral soft tissues: They are simple and rapid to use, they reduce the need for local anesthesia, they allow excellent control of bleeding during incision and they can also eliminate the need for sutures. Furthermore, the postoperative recovery is often asymptomatic thanks to the decontaminating, antalgic and biostimulant effects of laser radiation.

In short, the procedure, which produces excellent clinical results, is less invasive and less traumatic than the traditional approach. This is a particularly important consideration in children, who will more readily accept this treatment. Furthermore, laser treatments, compared with conventional procedures, are associ-

ated with a greatly reduced need for analgesics and anti-inflammatory medications.

Lasers are used in soft-tissue management to remove or treat lesions of the oral mucosa. All wavelengths of light with an affinity for hemoglobin and water (chromophores contained in the gingiva and mucosa) can be used for these applications: the argon, KTP, diode, Nd:YAG and CO₂ lasers are useful for soft-tissue cutting, vaporization and decontamination, achieving very good coagulation and hemostasis; they are also ideal for vascular lesions.^{5,6}

The erbium lasers, Er,Cr:YSGG and Er:YAG, are also suitable for these applications due to the good absorption of their light wavelengths by the water contained in the gingiva and oral mucosa, however, they are less effective at controlling bleeding. The performance of erbium lasers can be enhanced by the use of an air-water spray delivered through the laser handpiece. This ensures a clean incision and helps to avoid excessive increases in the temperature of the soft tissue during vaporisation; furthermore, the absence of peripheral necrotic tissue allows accurate biopsies (Figs. 1, 2).^{7,8}

Periodontics and orthodontics

The decontaminating effect of different lasers in pockets of periodontal disease has been widely demonstrated in adults, but data on laser-assisted therapy of periodontitis in young patients are lacking. Conversely, in the context of orthodontic treatments, there emerge many clinical situations

Figs. 3a–c Female patient, 9.2 years old. An orthodontic band was placed on 1.6: hyperplastic tissue (a). A minor laser-assisted treatment of oral soft tissue was performed to insert the palatal barr and elastic ligation.

Fig. 4a, b Male Patient, 7.4 years old. Interproximal caries of 7.5 (a). Before isolation with rubber dam, an Er:YAG laser preparation with minimum intervention is performed and analgesia is obtained by lasing (b).

Figs. 5a, b Enamel and dentin are etched, rinsed and dried (a). Final outcome (b).