

implants

the international C.E. magazine of oral implantology

1 2011



c.e. article

Sinus augmentation by
crestal approach with the
Sinus Physiolift device

clinical technique

Implant-prosthetic troubleshooting

industry

The implant-abutment connection:
Key to prosthetic success

practice

technology

efficiency

power

workflow

patient

implant inspir3D

advanc3D

assur3D

control3D

engag3D

determin3D

evolv3D

power3D

convinc3D

i-CAT[®] Precise[™]

Introducing
ALL NEW
i-CAT Precise™



implant inspir3D

POWERFUL. FAST. FLEXIBLE.

Introducing the all new i-CAT Precise. The power of i-CAT
in a package designed specifically for Implants and Oral Surgery.

Powerful Tools, Fastest Workflow, More Clinical & Dose Control.

www.i-CAT.com | 800 205 3570



facebook.com/ICAT3D
twitter.com/ICAT3D

i-CAT[®]

Available exclusively through
HENRY SCHEIN[®]
DENTAL

Welcome to *implants*



Torsten Oemus
Publisher
Dental Tribune International

The goal of this quarterly magazine is twofold. First, it seeks to share practical dental knowledge that can be put to use in your day-to-day practice. Second, it is a vehicle to help you chip away at your continuing education (C.E.) requirements.

The amount of new information available in the dental field about new products, techniques and research data is astounding. Running a practice and seeing patients leaves little time for catching up on the latest clinical news and product information. Thus, we hope *implants* will not only be a welcome respite for those rare chunks of time you can devote to leisurely reading, but one that provides a practical return on your investment by providing information that you can actually put to immediate use.

In addition, we know that taking time away from the practice to pursue C.E. credits is costly in terms of lost revenue and time. As a quarterly magazine, *implants* is here to help you chisel at least four C.E. credits per year out of your already busy life without the lost revenue and time away from your practice. To that end, every edition of *implants* will include at least one hour of ADA CERP-certified C.E. credit where readers can answer questions about the materials at www.dtstudyclub.com to earn this credit. Annual subscribers to the magazine (\$50) need only register at the Dental Tribune Study Club website to access these C.E. quizzes free of charge. In fact, even non-subscribers may take the C.E. quiz after registering on the DT Study Club website and paying a nominal fee.

If you are a practitioner with a penchant for words, it might also interest you to know that authors of the C.E.-accredited articles receive 15 percent of the fees collected from the non-subscribers who take the C.E. quiz online. The C.E. quiz for the articles in this edition will be available online on Nov. 9.

Dental Tribune America is part of the largest dental publishing network in the world, Dental Tribune International (DTI), which consists of 23 license partners around the globe. The DTI network publishes a variety of dental publications that are distributed in more than 90 countries. Please visit us online at www.dental-tribune.com to see the variety of publications we offer, and at www.dtstudyclub.com to see the complete list of online and offline C.E. opportunities available. In the meantime, we hope you enjoy the first edition and welcome your feedback.

Sincerely,

A handwritten signature in black ink, appearing to read 'Torsten Oemus'.

Torsten Oemus
Publisher

Familiar Confidence. Sensible Compatibility. Endless Opportunities.



internal hex

Surgically compatible with
Zimmer® Tapered Screw-Vent®



tri-cam

Surgically compatible with
NobelBiocare™ NobelReplace®



The infinity Dental Implant System

Familiar Confidence.

The infinity System allows you to place our implants with the familiar confidence you get from your existing system.

Sensible Compatibility.

Designed to work with your existing implant system, you have the flexibility to use your existing surgical drills, drivers, and prosthetics to place and restore the implant.

Endless Opportunities.

You will notice one difference with the infinity Implant...pricing.

We are committed to delivering a compatible implant at pricing that creates significant opportunities for both you and your patients.

Each Infinity Implant only

\$145⁹⁹

Give us a call today to experience infinity!



infinity
Dental Implant System

For more information, visit at

acesurgical.com/infinity.html

or call today

800.441.3100



ACE Surgical Supply Co., Inc. • 1.800.441.3100 • acesurgical.com



NobelBiocare™ and NobelReplace® are trademarks of Nobel Biocare Services AG. • Zimmer® and Tapered Screw-Vent® are registered trademarks of Zimmer Dental, USA



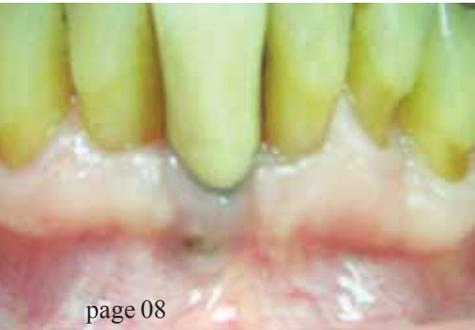

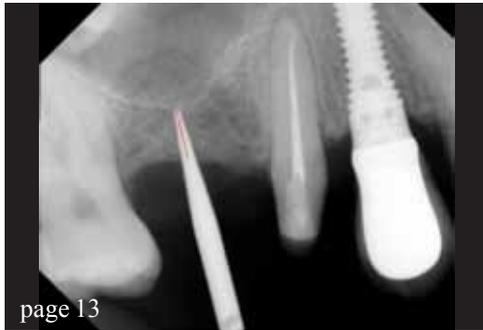

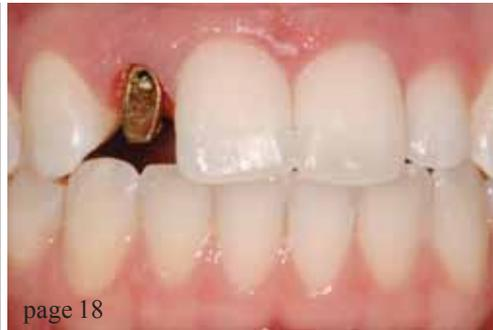

| C.E. article

- 08 The etiology of various types of **failure modes** in oral implantology
_Dov M. Almog, DMD
- 13 Sinus augmentation by crestal approach with the **Sinus Physiolift device**
_Rosario Sentineri, DDS, MD, and Giorgio Dagnino, DDS
- 18 The future of implant-supported restoration utilizing **CAD/CAM technology**
_Robert Humphries, DDS, MS

| clinical technique

- 22 **Implant-prosthetic** troubleshooting
_Georg Bach, DDS, and Christian Müller, ZTM
- 30 The maintenance of **crestal bone** around dental implants
_Mohammed A. Alshehri, BDS

| industry

- 39 What is **Sinus Physiolift?**
- 41 Foresight in **implant planning**

- 43 Quick Up method eliminates risk of **accidental locking of dentures to implant**, cuts procedure time in half
- 45 D4D Technologies releases **E4D Compass**
- 46 BIOMET *3i* introduces **OSSEOTITE 2**
- 47 The **implant-abutment connection**: Key to prothetic success

| about the publisher

- 49 _submissions
- 50 _imprint



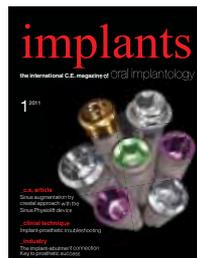

| on the cover

Clockwise from top right: ScrewIndirect, RePlant, ScrewPlant, InterActive, SwishPlus, GoDirect, (center) Legacy3. Cover image provided by Implant Direct.



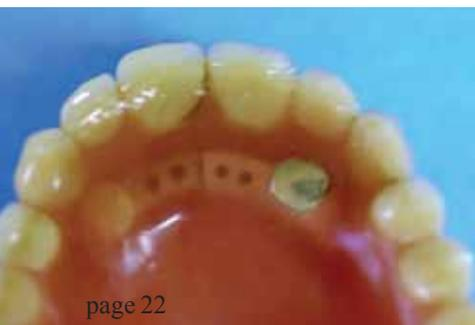

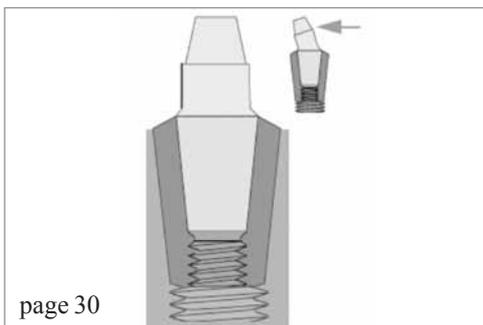

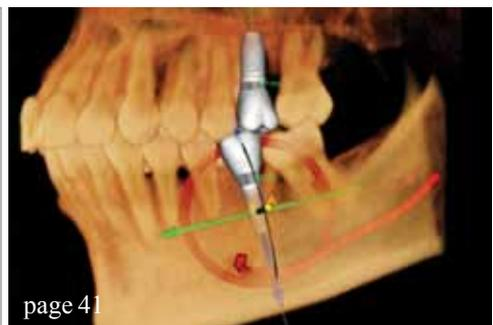

ATLANTIS™

– the freedom of unlimited possibilities

Abutments as individual as your patients

Available for all major implant systems and in your choice of titanium, gold-shaded titanium and four shades of zirconia, Atlantis™ patient-specific CAD/CAM abutments help to eliminate the need for inventory management of stock components and simplify the restorative procedure.

Atlantis™ Abutments are comprised of a unique combination of four key features, known as the Atlantis BioDesign Matrix™. Together, these features work to support soft tissue management for ideal functional and esthetic results.

Just take an implant-level impression, send it to your laboratory and ask for Atlantis today.

Atlantis BioDesign Matrix™



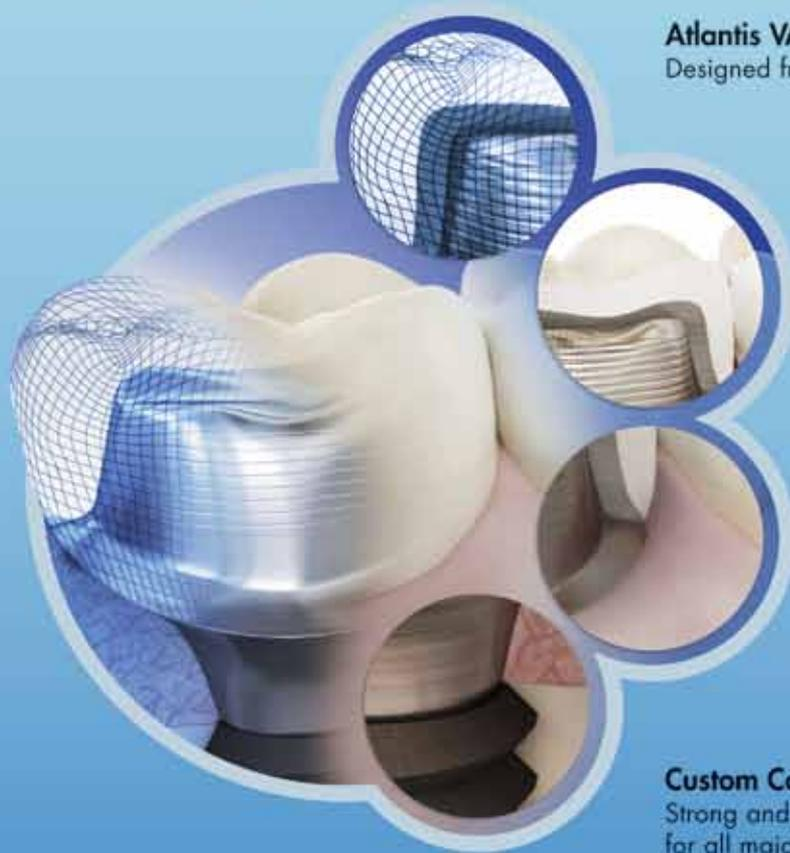

Atlantis VAD™

Designed from the final tooth shape.

Natural Shape™

Shape and emergence profile based on individual patient anatomy.

Soft-tissue Adapt™

Optimal support for soft tissue sculpturing and adaptation to the finished crown.

Custom Connect™

Strong and stable fit – customized connection for all major implant systems.

**ASTRATECH
DENTAL**
Get Inspired

ASTRA
ASTRATECH

800-531-3481 | www.astratechdental.com

The etiology of various types of failure modes in oral implantology

Author_Dov M. Almog, DMD

_c.e. credit part I

This article qualifies for C.E. credit. To take the C.E. quiz, log on to www.dtstudyclub.com. The quiz will be available on Nov. 9.

_To date, the diagnostic realm of pre-operative examination in oral implantology has been frequently reviewed and researched. In this article we will discuss the possible etiology and diversity of potential implant failures associated with confining our pre-operative examination to two-dimensional radiographic images rather than cone-beam computed tomography (CBCT) three-dimensional based dental imaging technologies.

In recent years, CBCT dental imaging technologies have started to make big inroads into every discipline in our profession, expanding the horizons of clinical dental practice by adding a third dimension to craniofacial treatment planning. CBCT-based dental imaging captures a volume of data, and through a reconstruction process, it constructs images that do not contain distortion, magnification and/or overlap of anatomy.

In the same slices, different views are feasible with one exposure, taking the guesswork out of oral implantology.

Additionally, these imaging systems' effective radiation doses, measured in Microsieverts are much lower in dose compared to a full mouth series of periapical radiographs (digital or even D speed film). According to dental practitioners who are placing implants, using this technology also makes them more proficient.

Essentially, CBCT dental imaging was a paradigm shift, especially for oral implantology where measurements are precise and provide practitioners clear insight into a patient's anatomical relationships. CBCT-based dental imaging uses advanced technology to provide the most complete anatomical information on a patient's oral and maxillofacial region, including the mouth, face, jaws, TMJ and other areas, leading to

Fig. 1a A postoperative periapical radiograph revealing the dental implant perforating the maxillary left sinus. (Photos/Provided by Dov M. Almog)

Fig. 1b A postoperative cross-sectional slice utilizing the i-CAT™ three-dimensional CBCT (Imaging Sciences International, Hatfield, Pa.) reveals the dental implant perforating the maxillary left sinus from a different perspective.

Fig. 1c A postoperative three-dimensional virtual rendering (3DVR) utilizing the i-CAT CBCT provides a visual demonstration of the extent to which the dental implant penetrated into the maxillary left sinus.





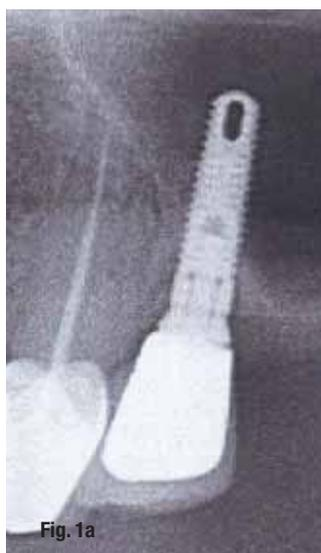

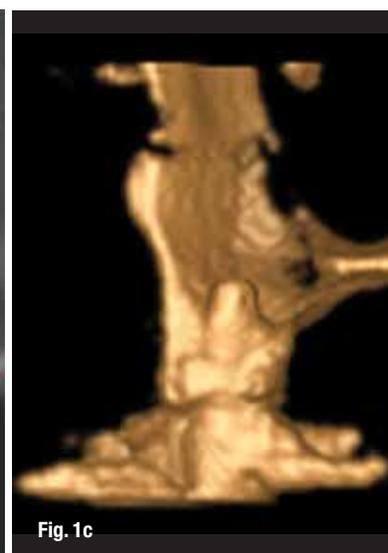

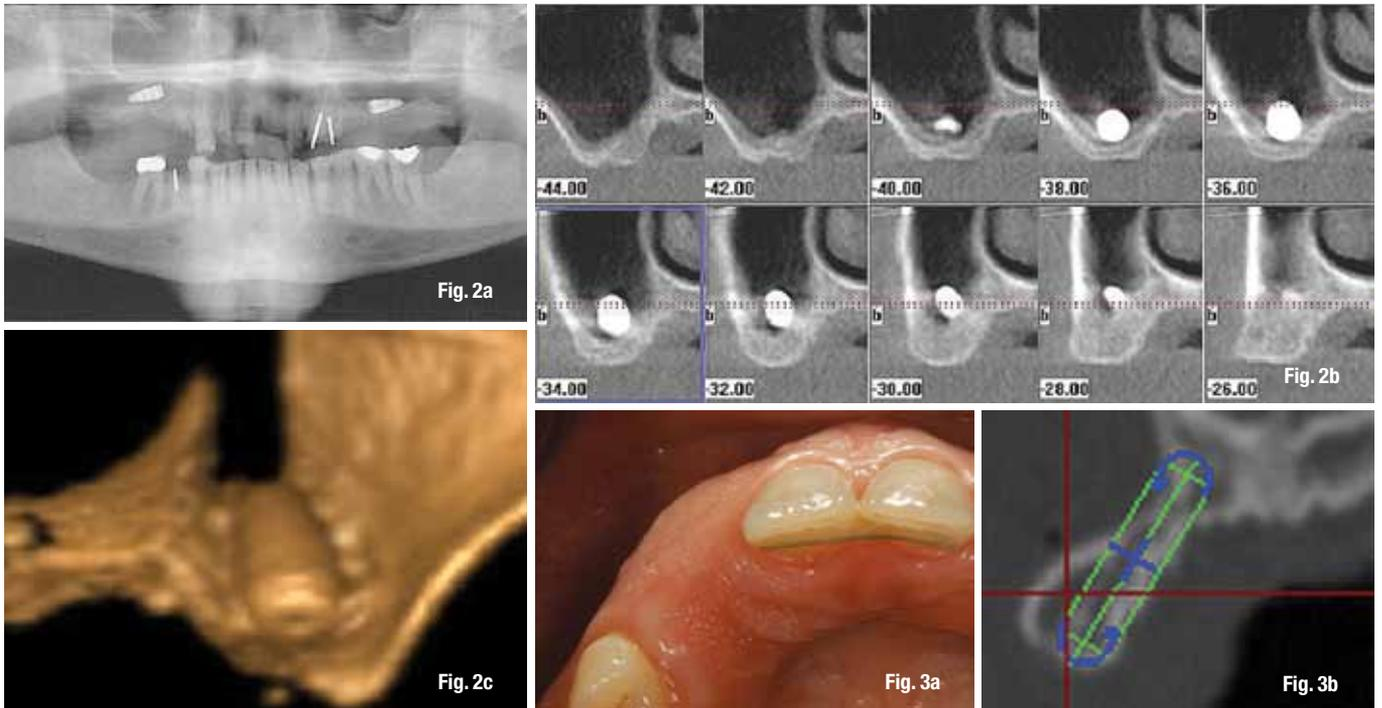

enhanced treatment planning and predictable treatment outcomes.

As far as other physical mechanisms contributing to implant failure modes, for the most part, the research and review papers concluded that the crown-to-root ratio guidelines associated with natural teeth should not be applied to a crown-to-implant restorations ratio. According to these papers, the crown-to-implant ratios of those implants that were considered successful at the time the reviews took place were similar to those implants that failed. Apparently, according to some of these papers, the guidelines that are used by some clinicians to determine the future prognosis of implant-supported restorations lack scientific validation as far as the possible grounds for implant fractures.

Furthermore, while the overall success rate of dental implants is high, accomplishing predictable reconstruction and esthetic results for single or multiple teeth replacements with dental implants is challenging. As dental implants become an increasingly viable treatment for replacing missing teeth, we may encounter more random maxillofacial anatomic and occlusal conditions.

The consequences

As far as oral implantology, like several institutions and authors have forecasted,^{1,2} with the rapidly aging population trend in the developed world and the resulting enormous unmet need for replacement of teeth, the growth in implant-based dental reconstruction products and services outstripped

all other areas in dentistry. What's more, in recent years implant dentistry and implant-based dental reconstructions have become part of the curriculum in the undergraduate and graduate programs of dental schools.³

Yet, a large number of dental practitioners, including generalists and specialists, with different levels of proficiency who saw the opportunity to move into these sophisticated oral implantology arenas, continue to overlook the advantages of CBCT, and as a result we are observing a diversity of abnormal complications associated with these surgical procedures.

Dental practitioners can obtain only vague dimensions from traditional two-dimensional intraoral and extra-oral radiographic images due to magnification variations as a result of positioning and projection of anatomical structures, their properties and relationships. It is very difficult for traditional radiographs, such as periapical and panoramic images, to precisely replicate the anatomical structures captured on their receptors.

Traditional two-dimensional radiographic images essentially exhibit magnification, distortion, overlap of anatomical structures, restricted clarity and lack of accuracy in measurements, and therefore, the dimensions or determination of precise anatomical structures' relationships are inaccurate. In addition to that, two-dimensional radiographic images do not allow for three-dimensional virtual rendering (3DVR).

A literature and Internet search revealed several published research and review papers on implant failures.⁴⁻¹² One common failure associated with dental practitioners restricting their diagnostic field to two-

Fig. 2a_ A postoperative panoramic radiograph revealing two dental implants displaced in the right and left maxillary sinuses.

Fig. 2b_ Postoperative cross-sectional slices through one of the displaced implants in the right maxillary sinus utilizing the i-CAT CBCT that reveals the dental implant and its anatomic orientation in the buccal lingual perspective.

Fig. 2c_ A postoperative 3DVR of the displaced implant provides the surgeon feedback as to the surgical approach. In this case, a Caldwell-Luc procedure was performed using a bur to create an access window through the lateral wall of the maxilla, thereby gaining direct access to the displaced implant.

Fig. 3a_ What dental practitioners see clinically does not always reflect the correct alveolar bone anatomy underneath the surface.

Fig. 3b_ Pre-operative diagnostic dental image utilizing the i-CAT CBCT. The CBCT-based cross-sectional slice in the edentulous area of teeth #6 and 7 revealed in advance a natural buccal concavity in the alveolar bone, requiring bone grafting prior to or during the implant procedure.